

FIG. 1

Y-Z: SAGITTAL PLANE  
X-Z: TRANSVERSE PLANE  
X-Y: FRONTAL PLANE  
  
Z AXIS: ANTERIOR-POSTERIOR DIRECTION  
X AXIS: LATERAL-MEDIAL DIRECTION  
Y AXIS: CEPHALAD-CAUDAL DIRECTION

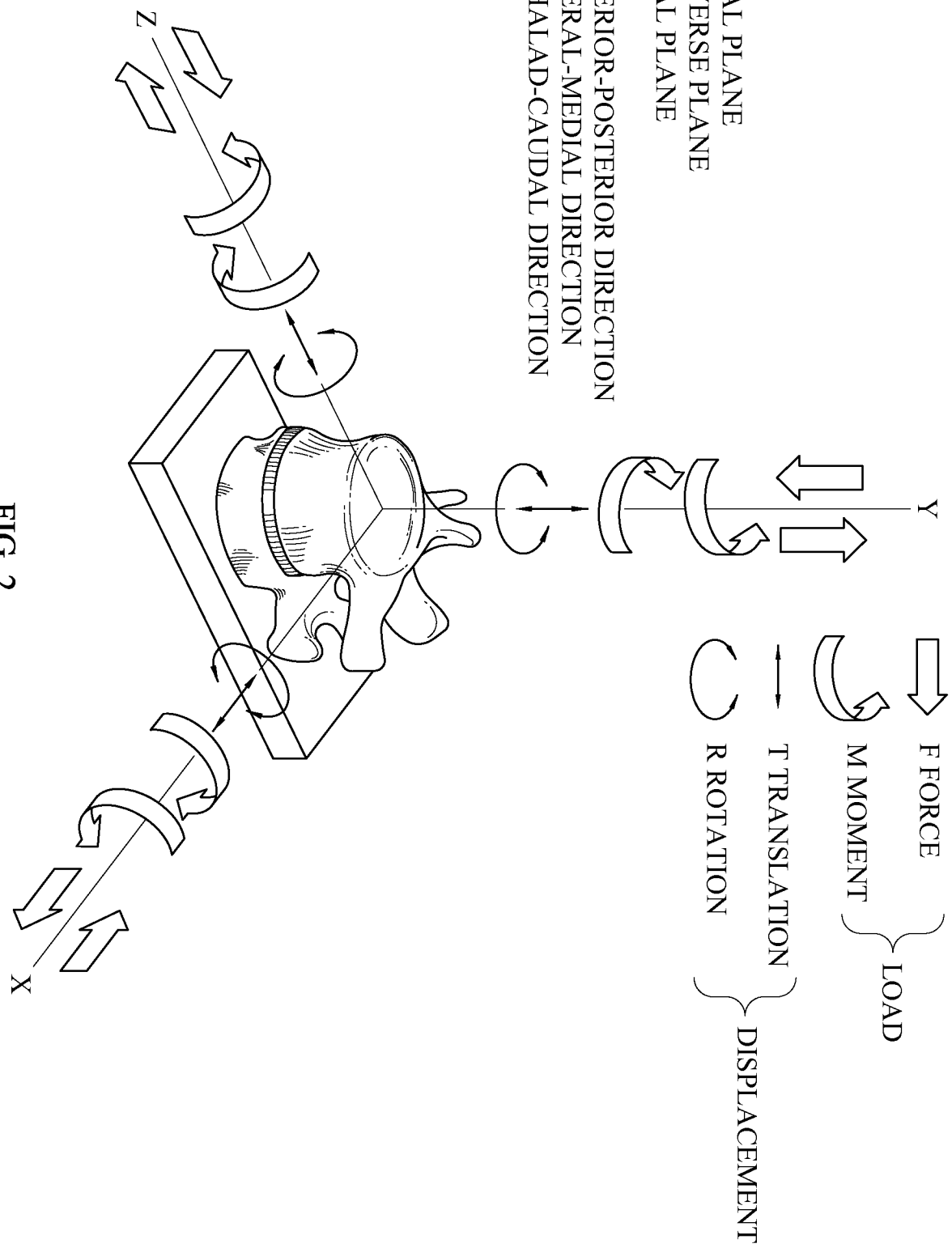

FIG. 2

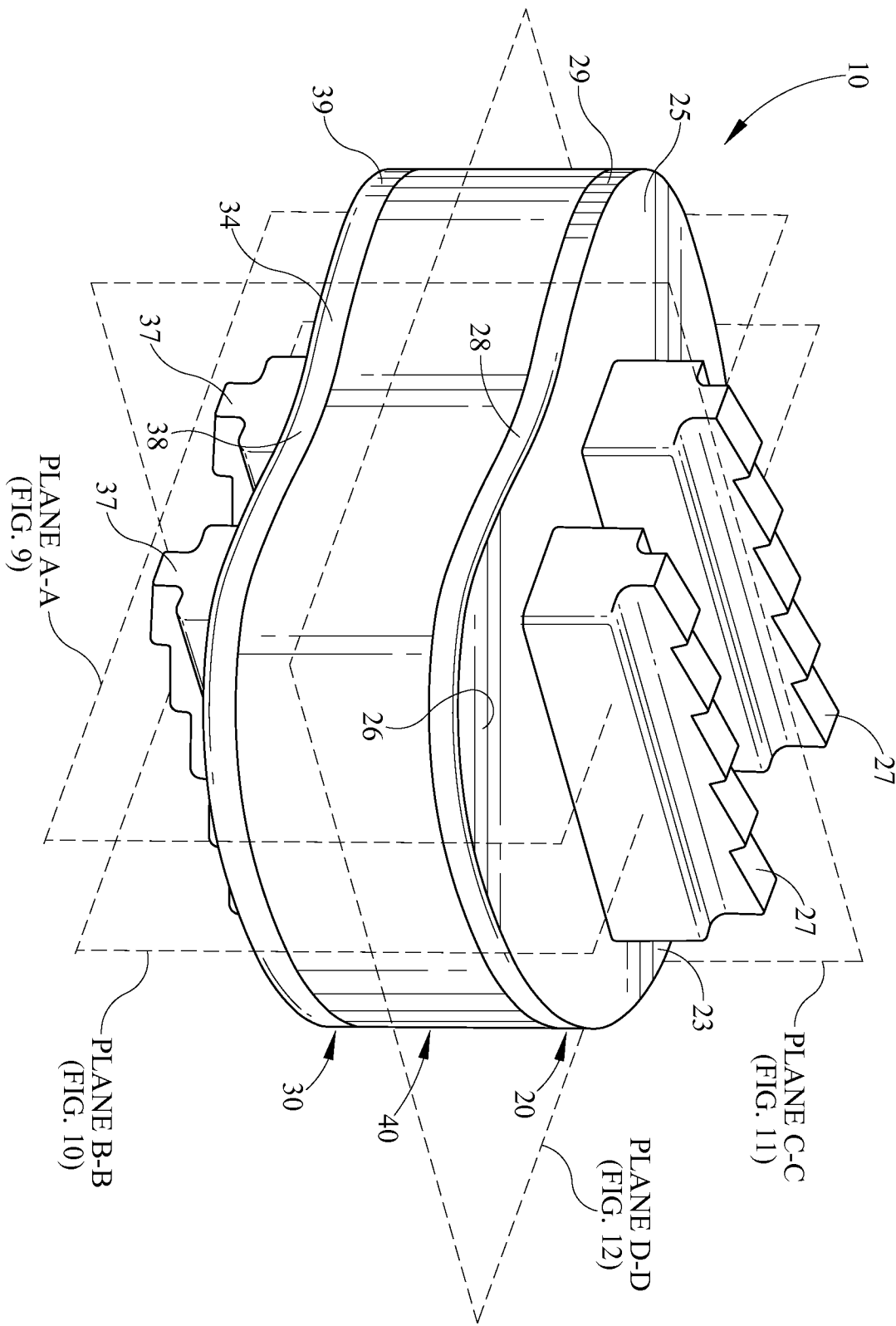

FIG. 3

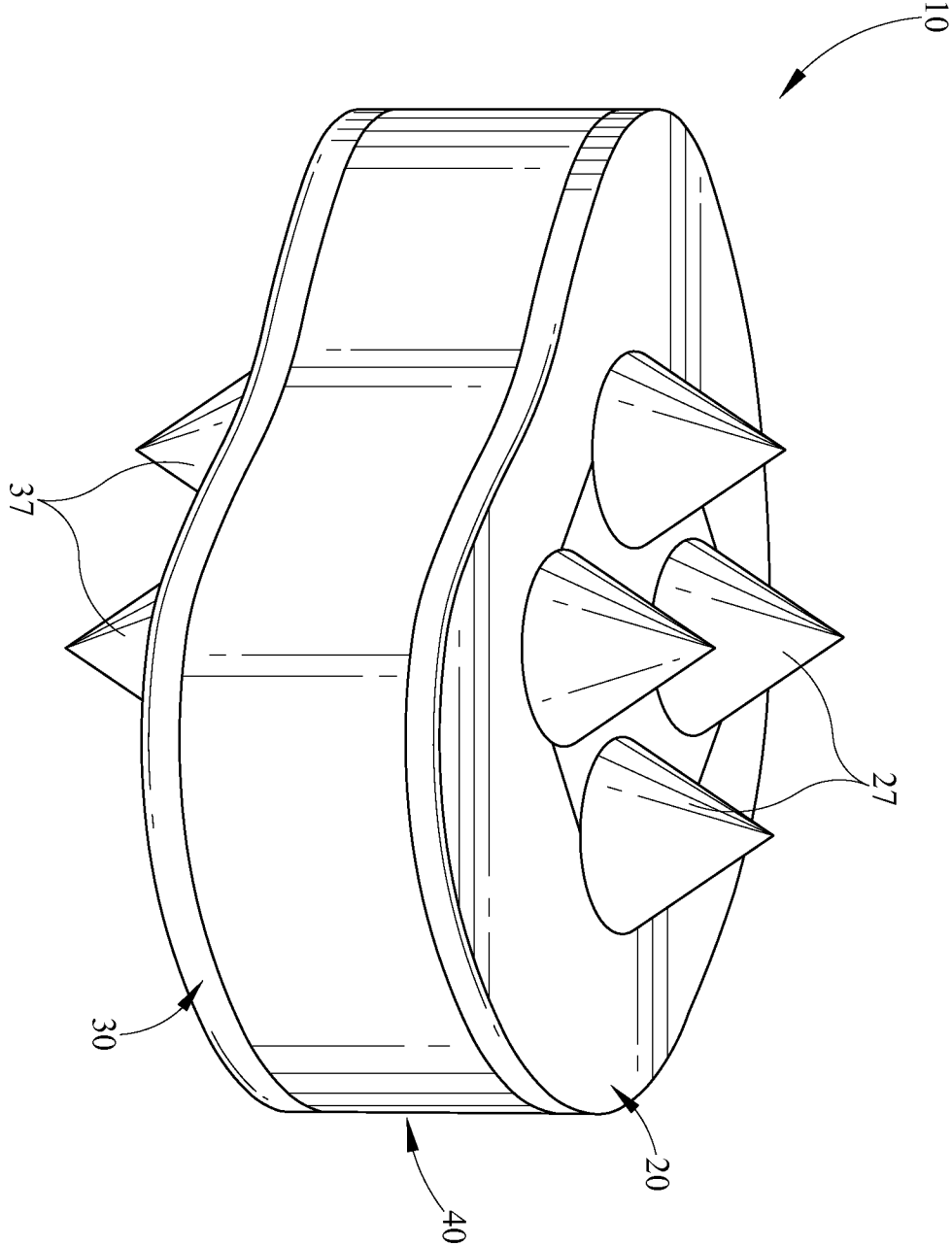

FIG. 3a

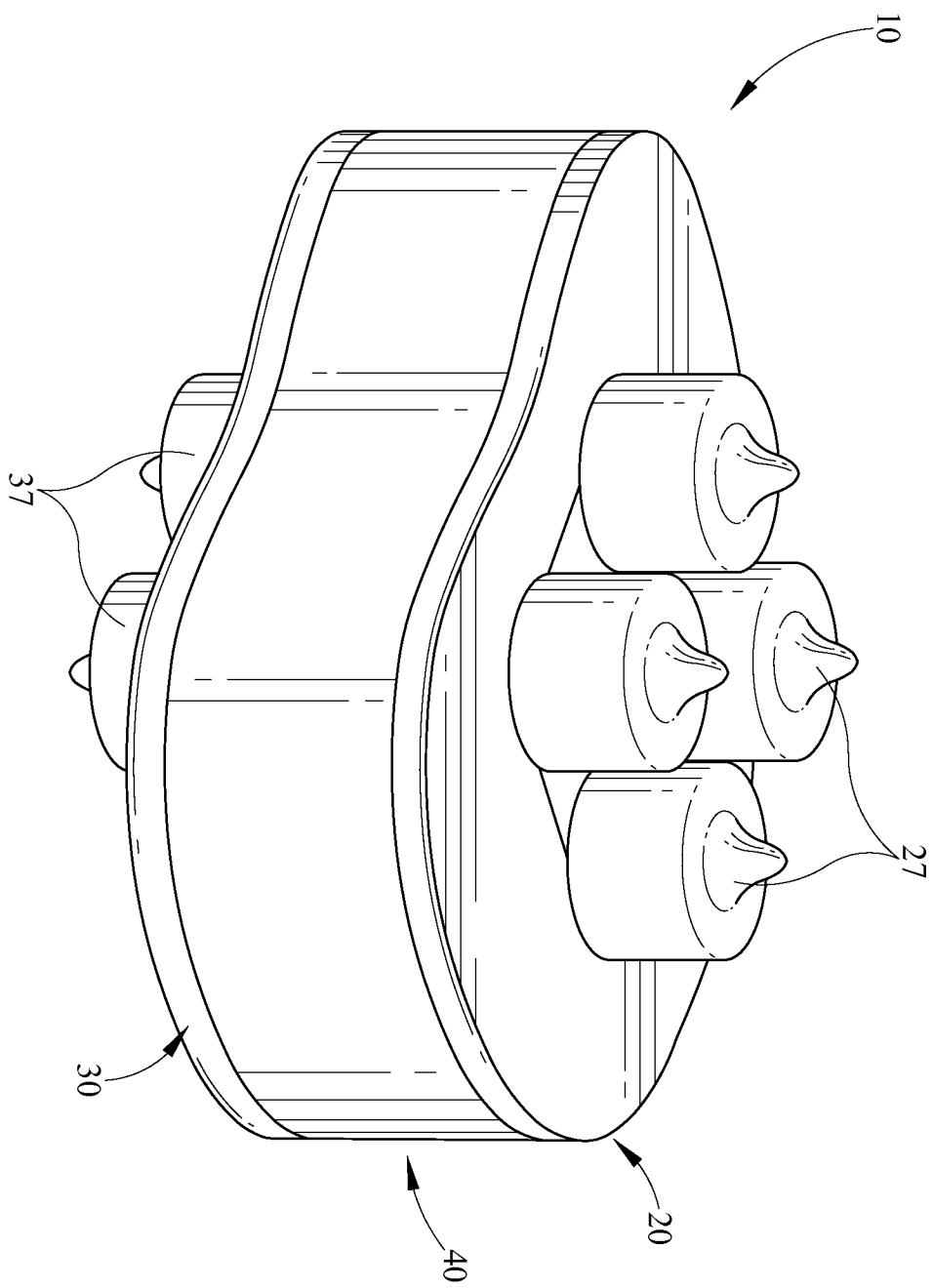

FIG. 3b

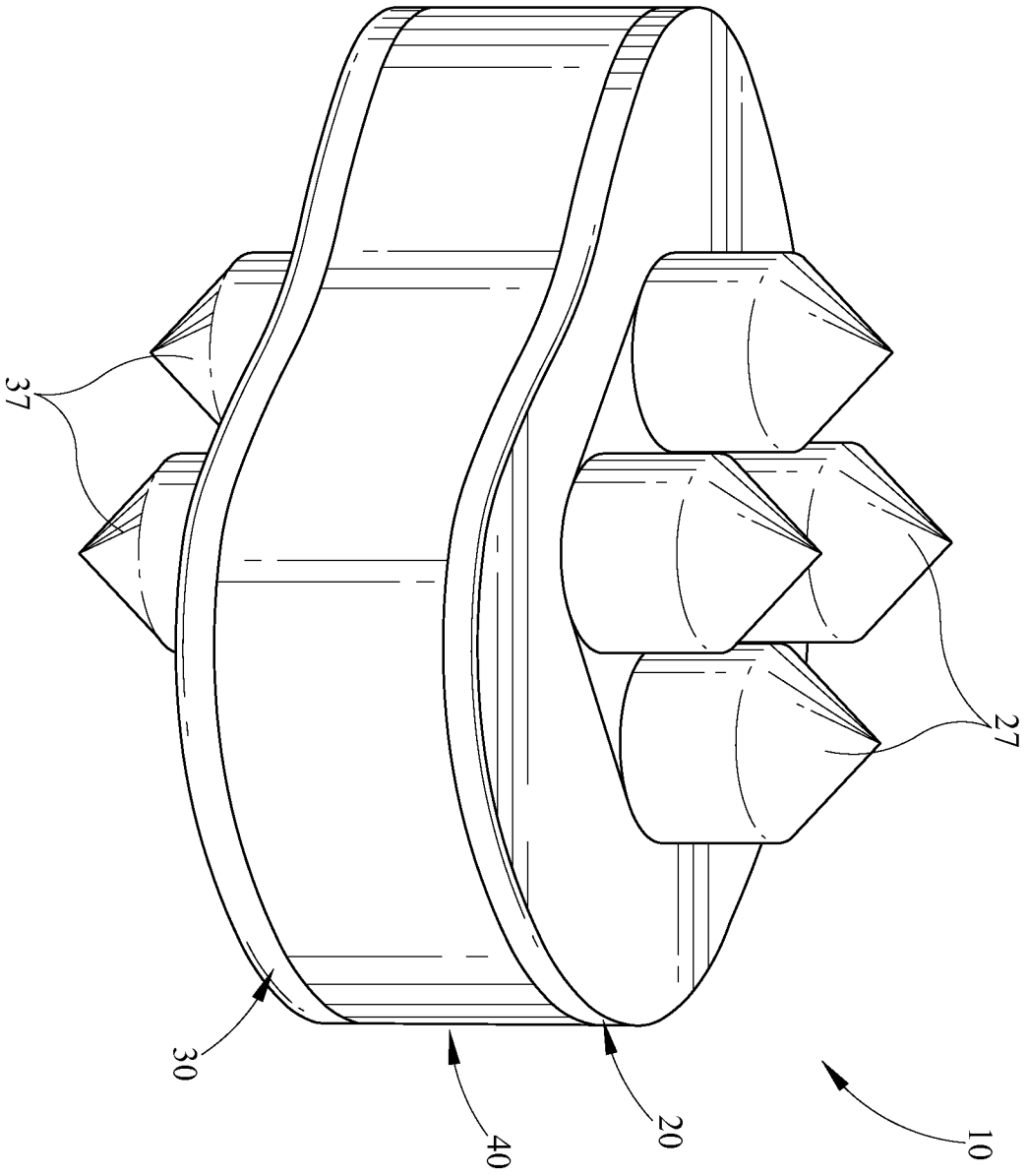

FIG. 3c

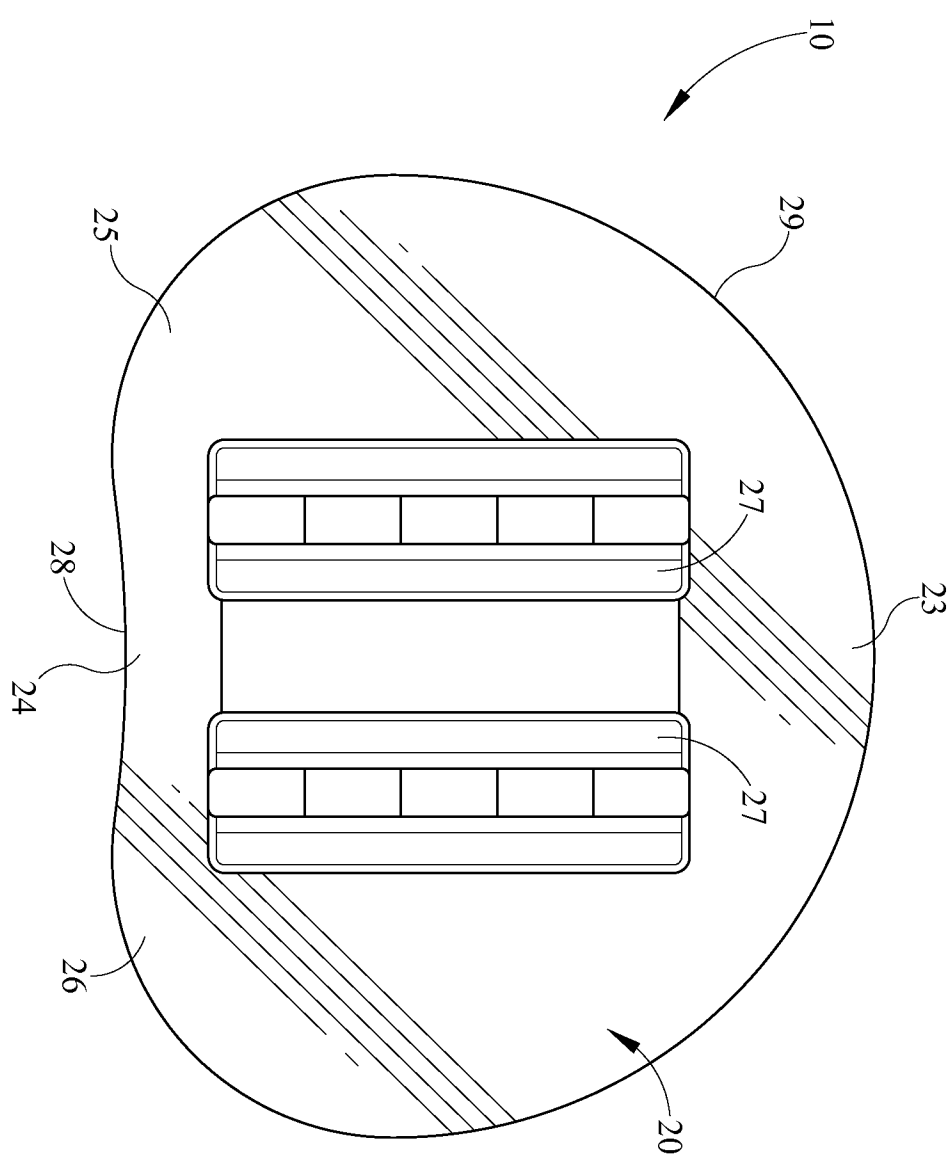

FIG. 4

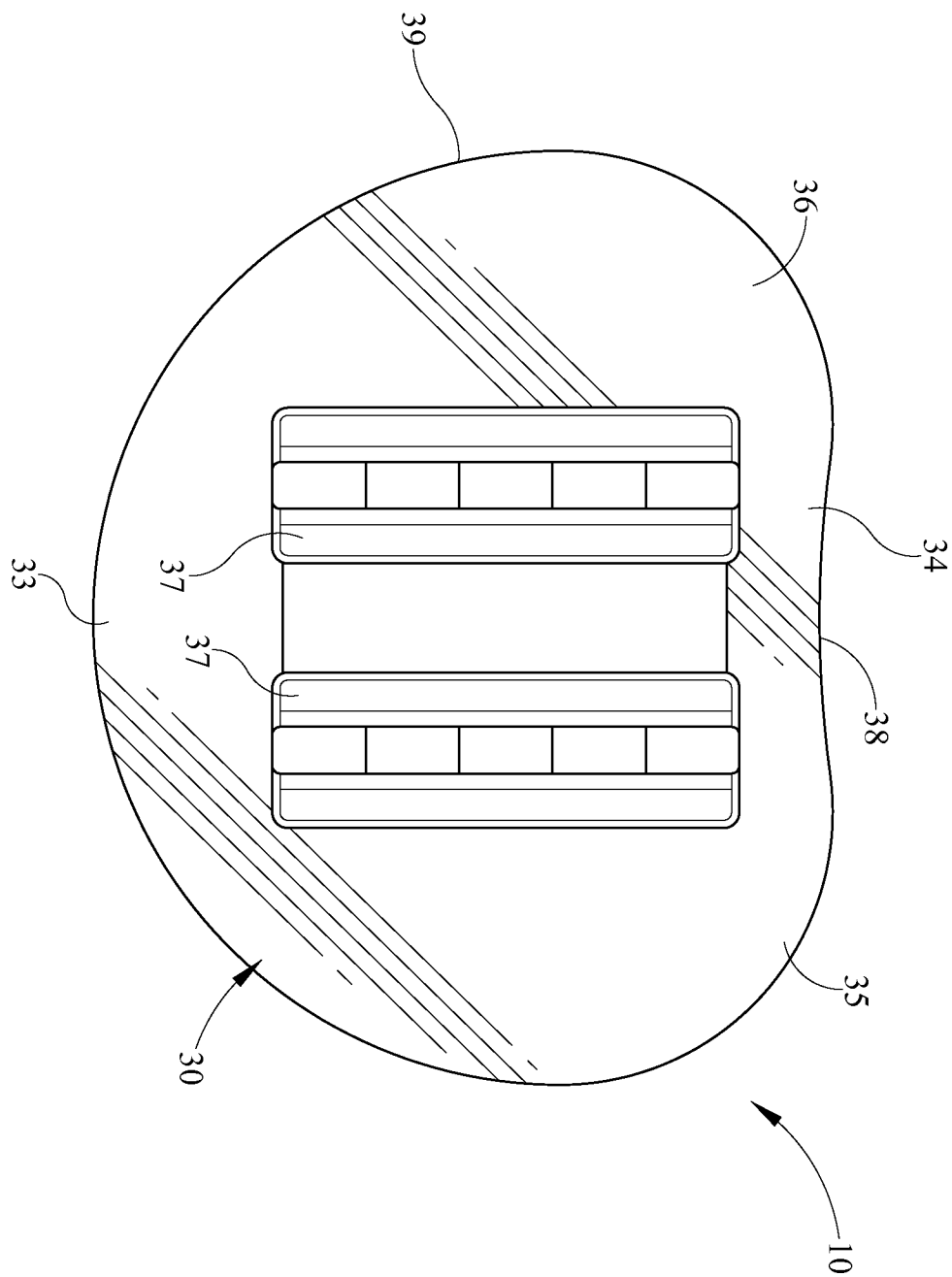

FIG. 5



FIG. 6



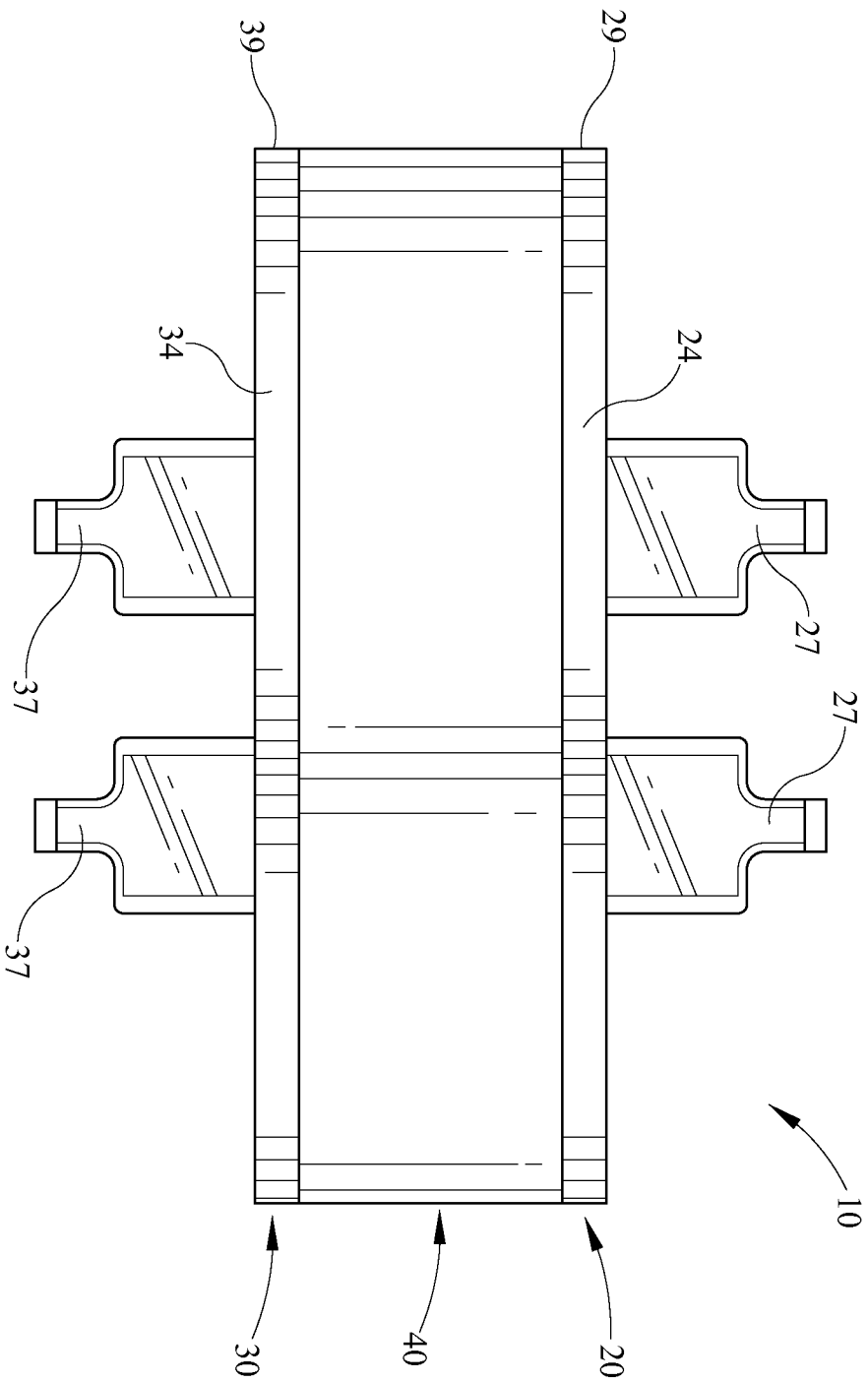

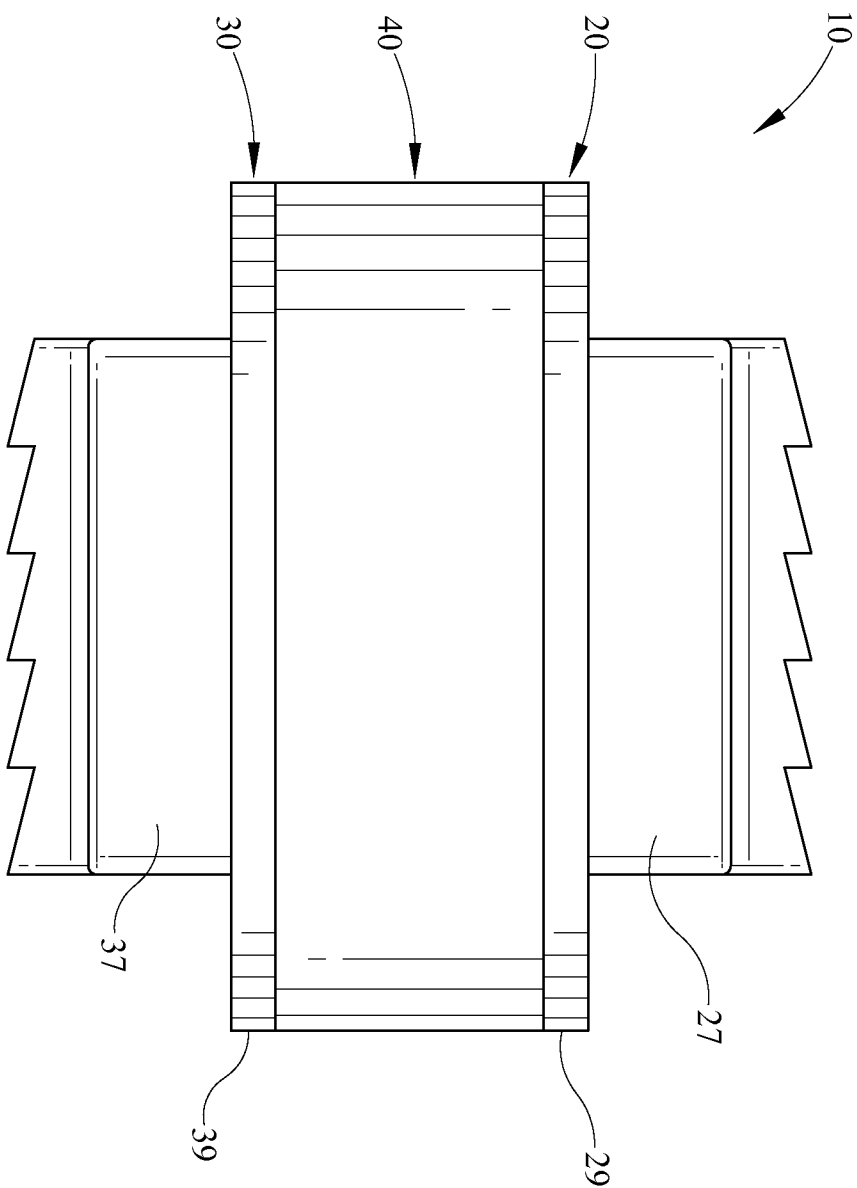

FIG. 7

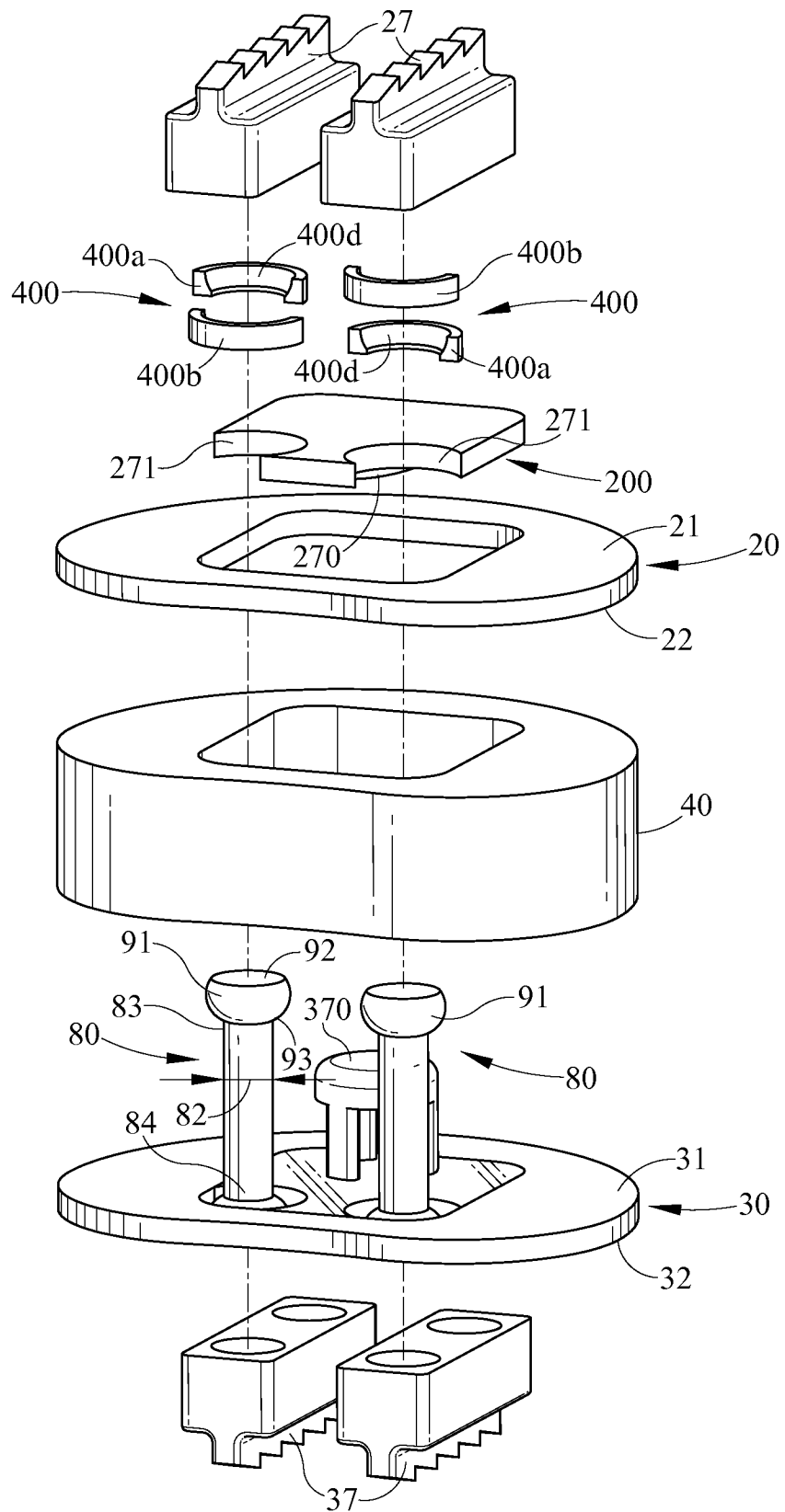

FIG. 8

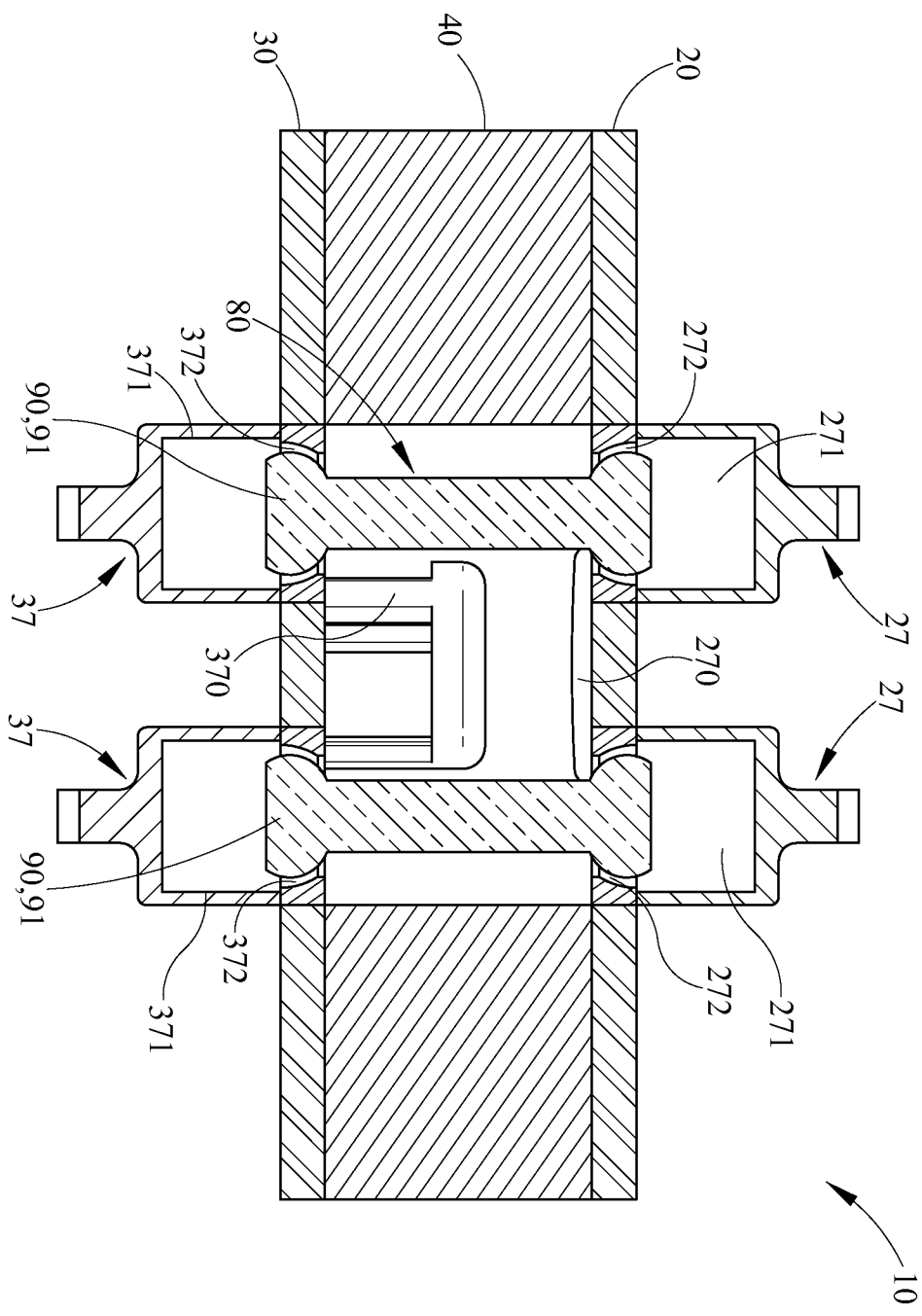

FIG. 9

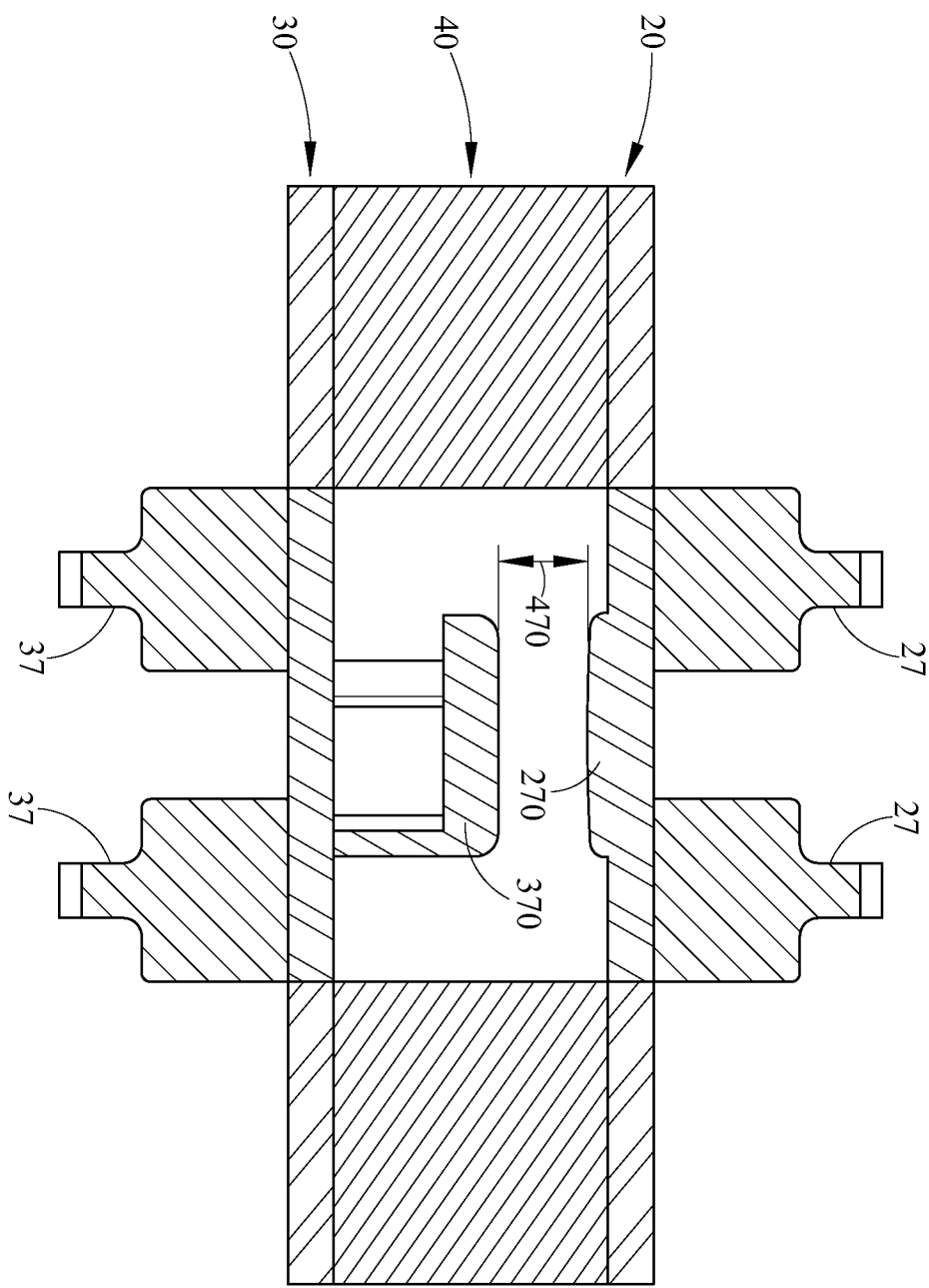

FIG. 10

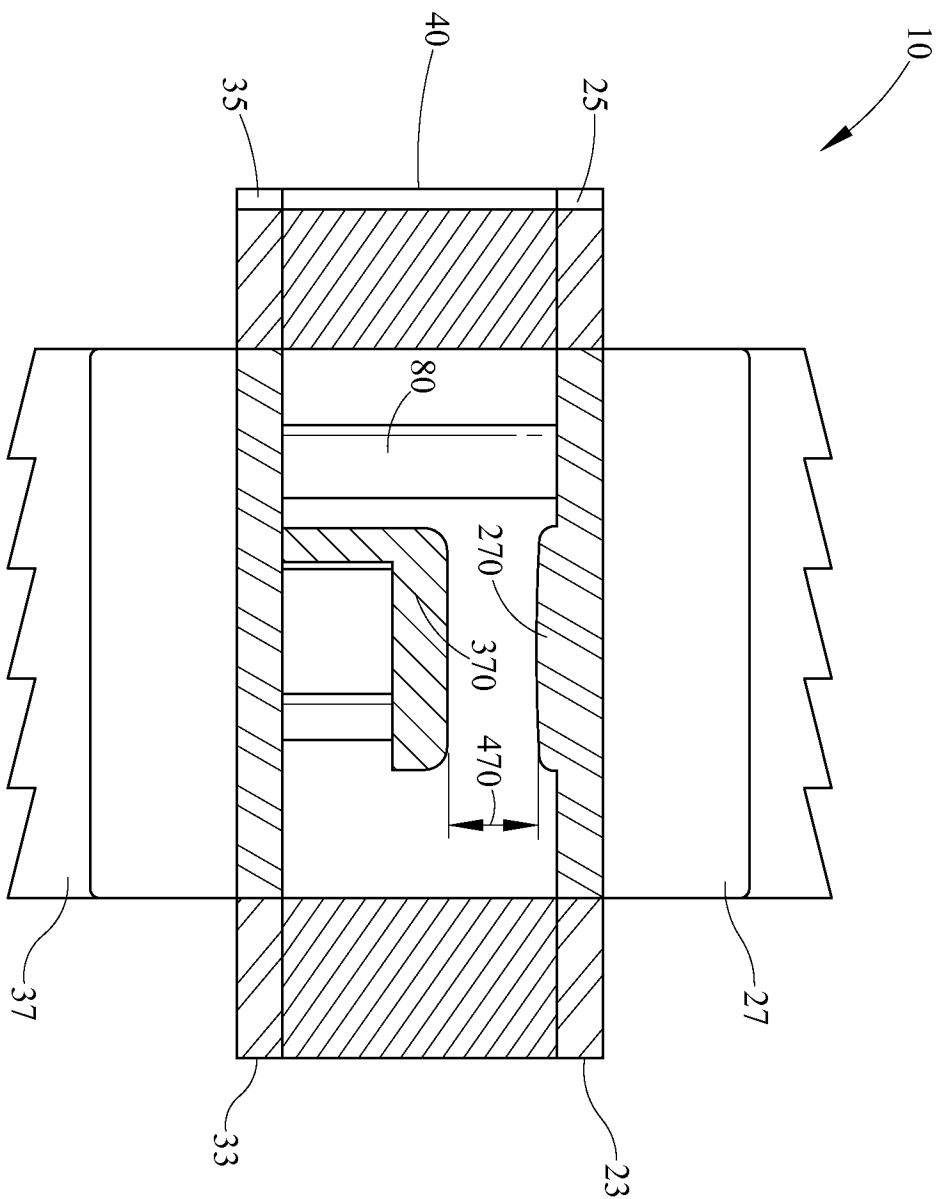

FIG. 11

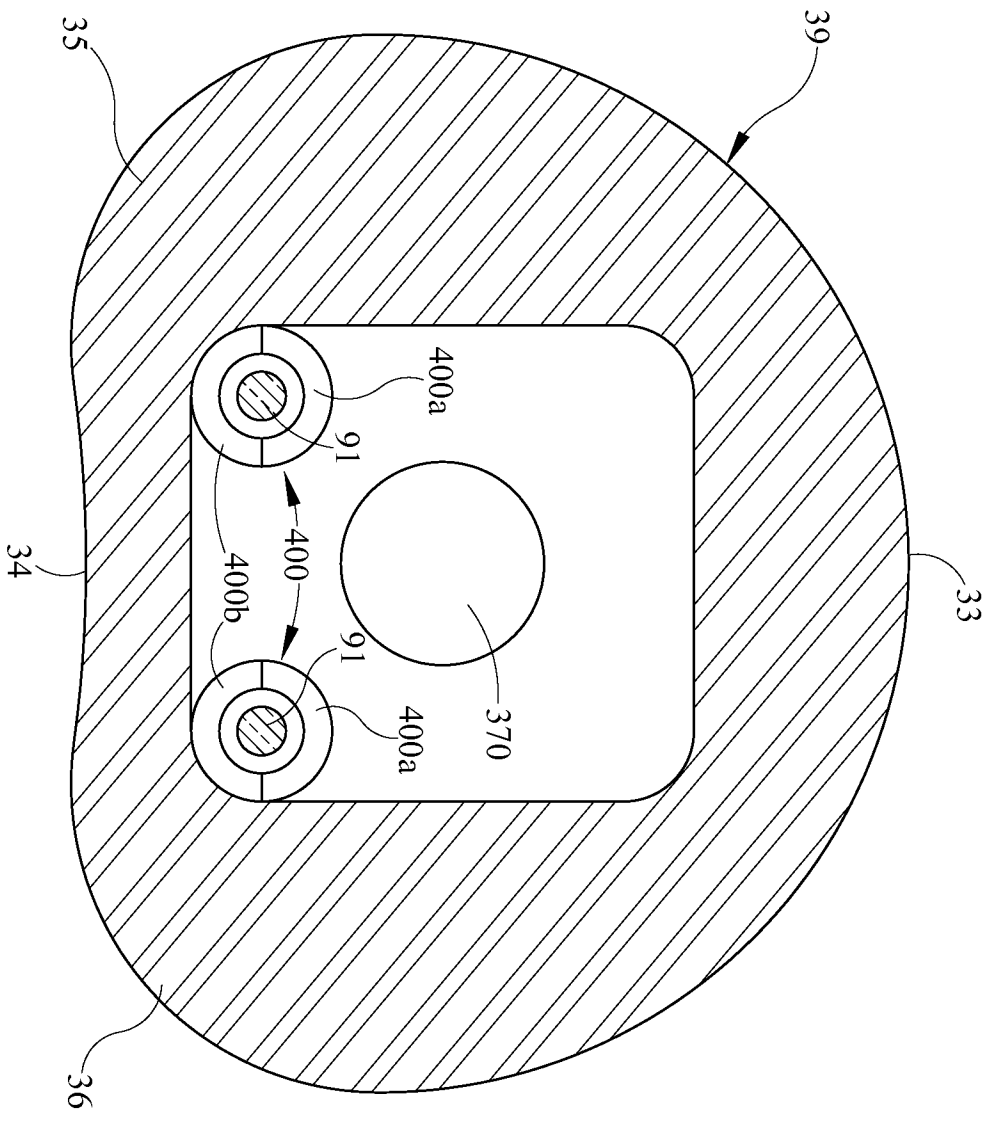

FIG. 12

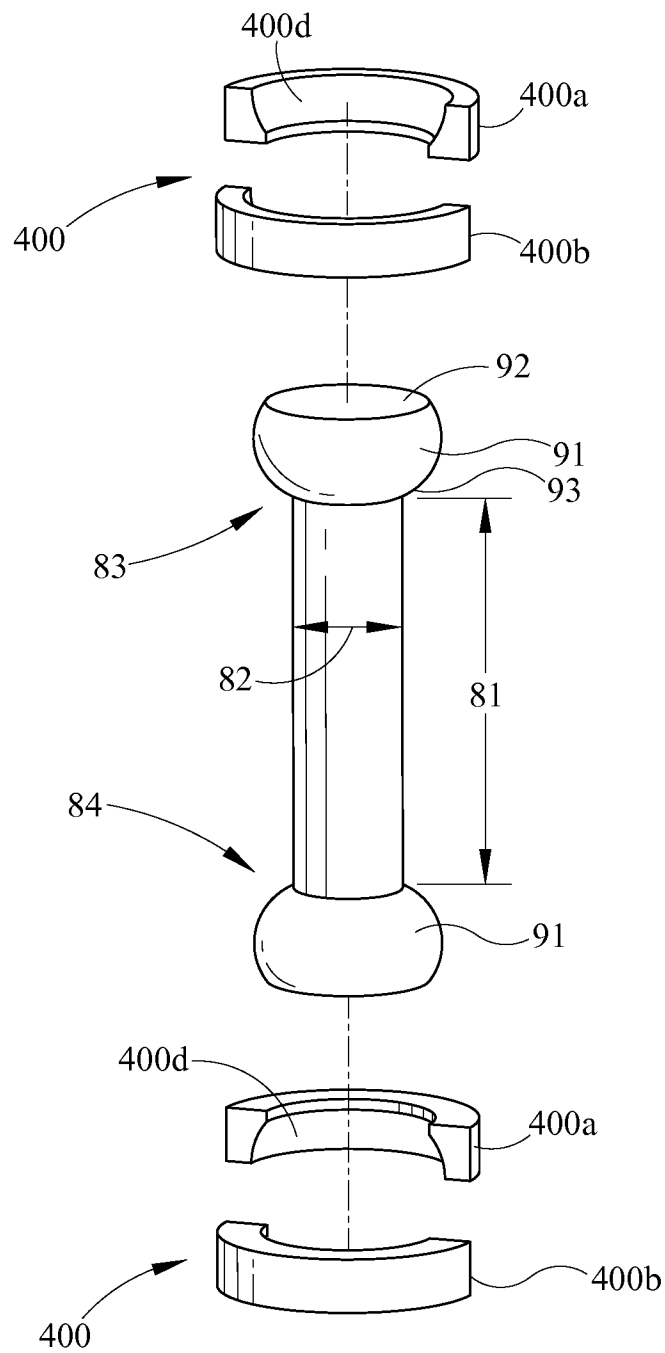

FIG. 13



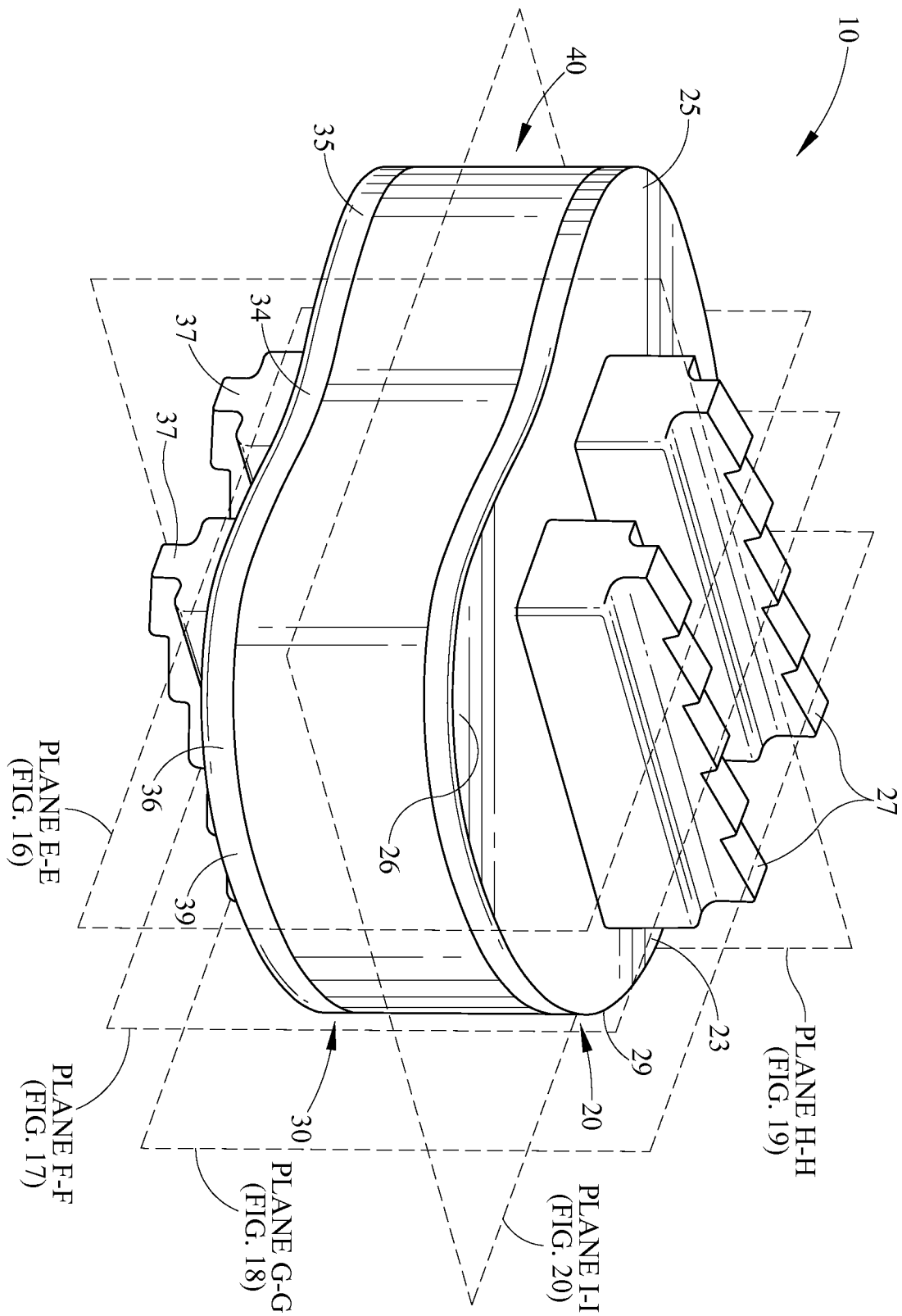

FIG. 14

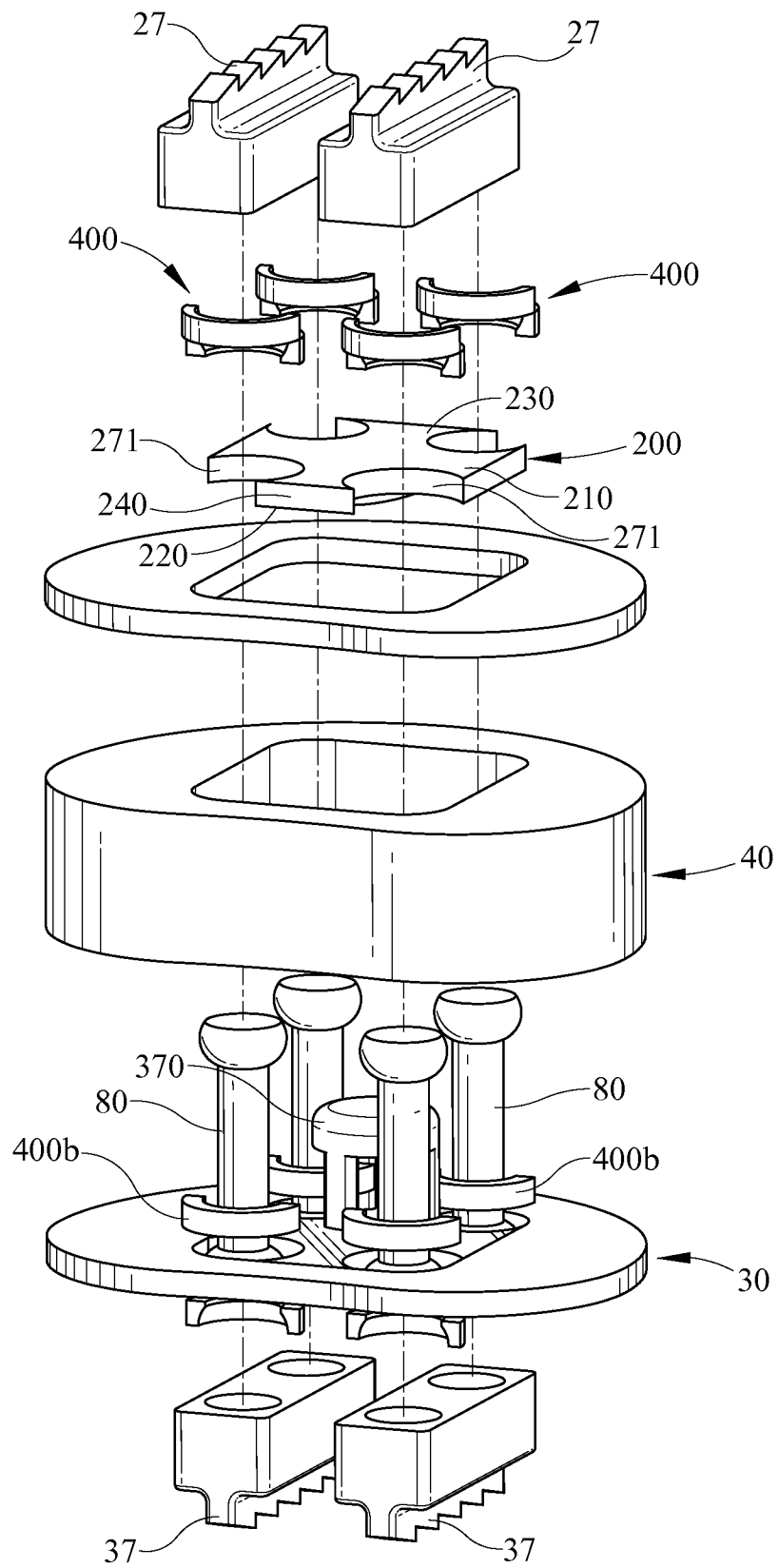

FIG. 15

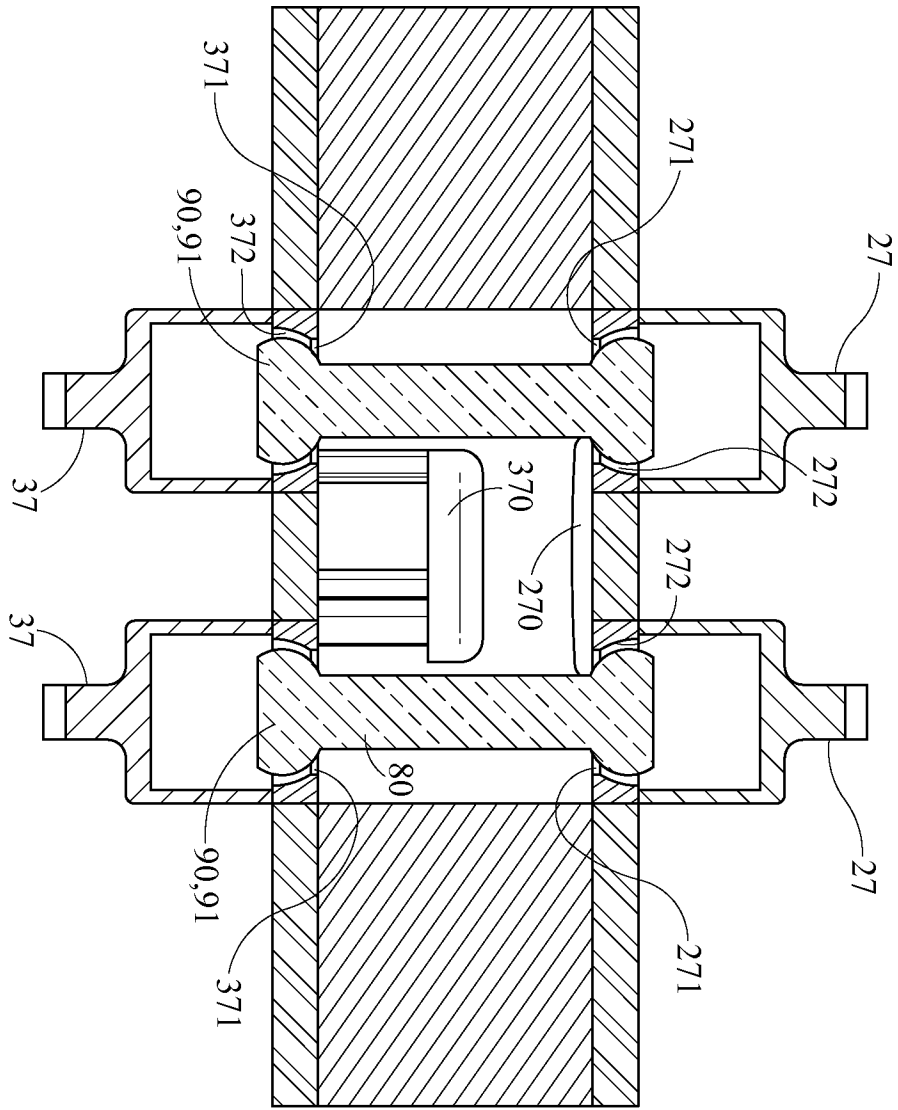

FIG. 16

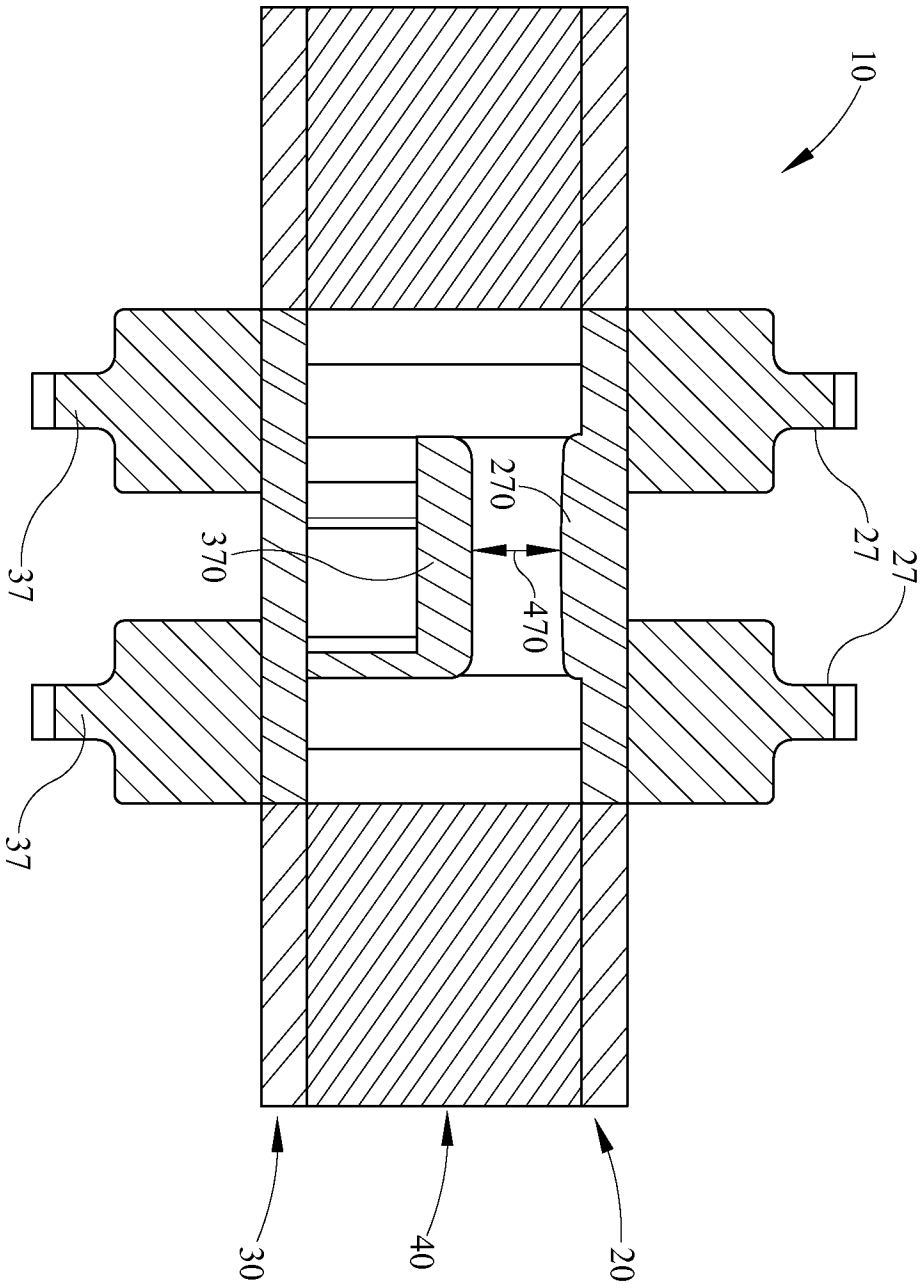

FIG. 17

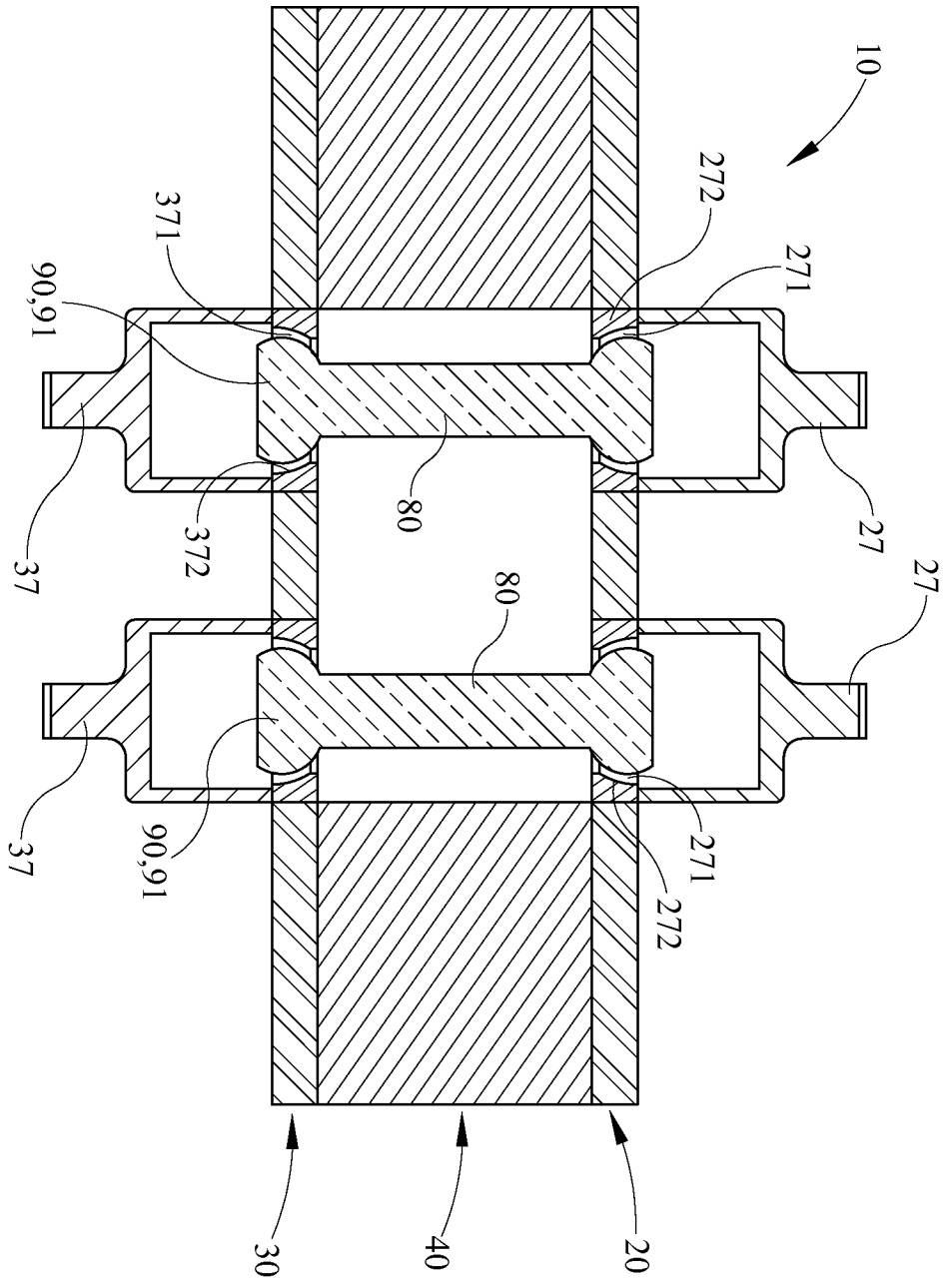

FIG. 18

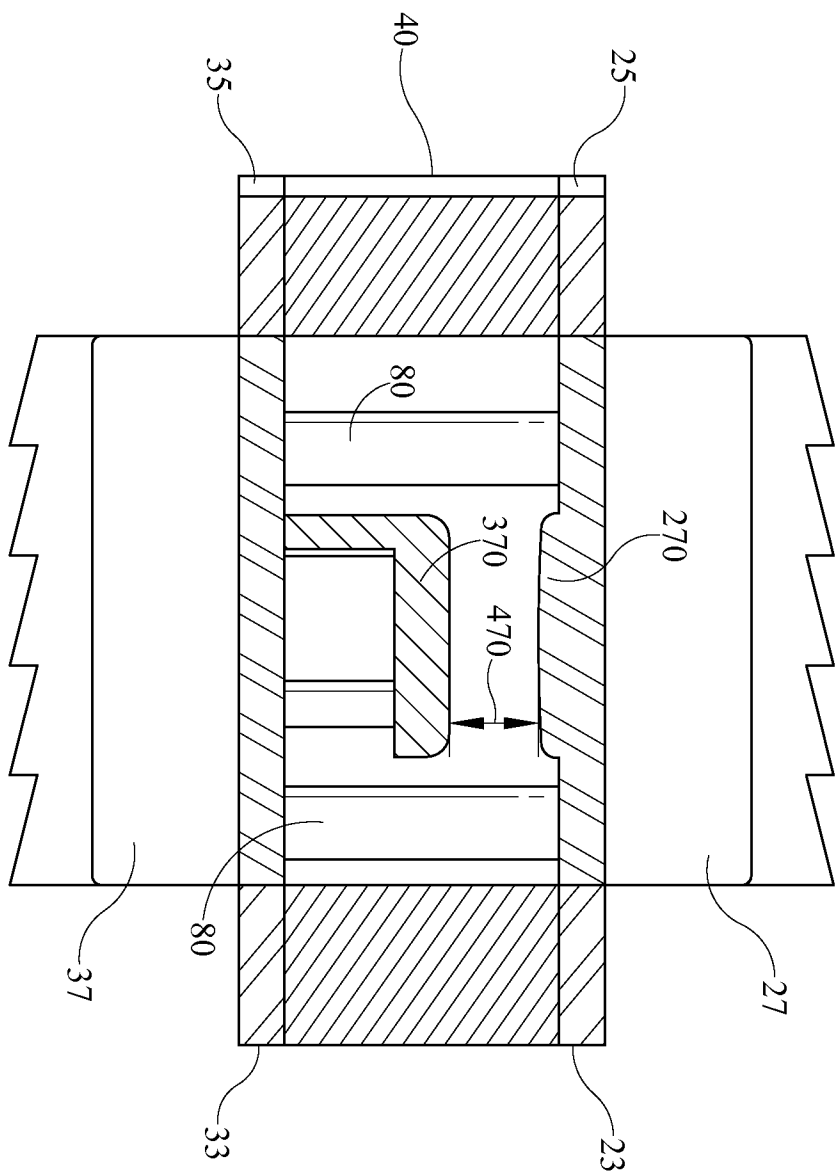

FIG. 19

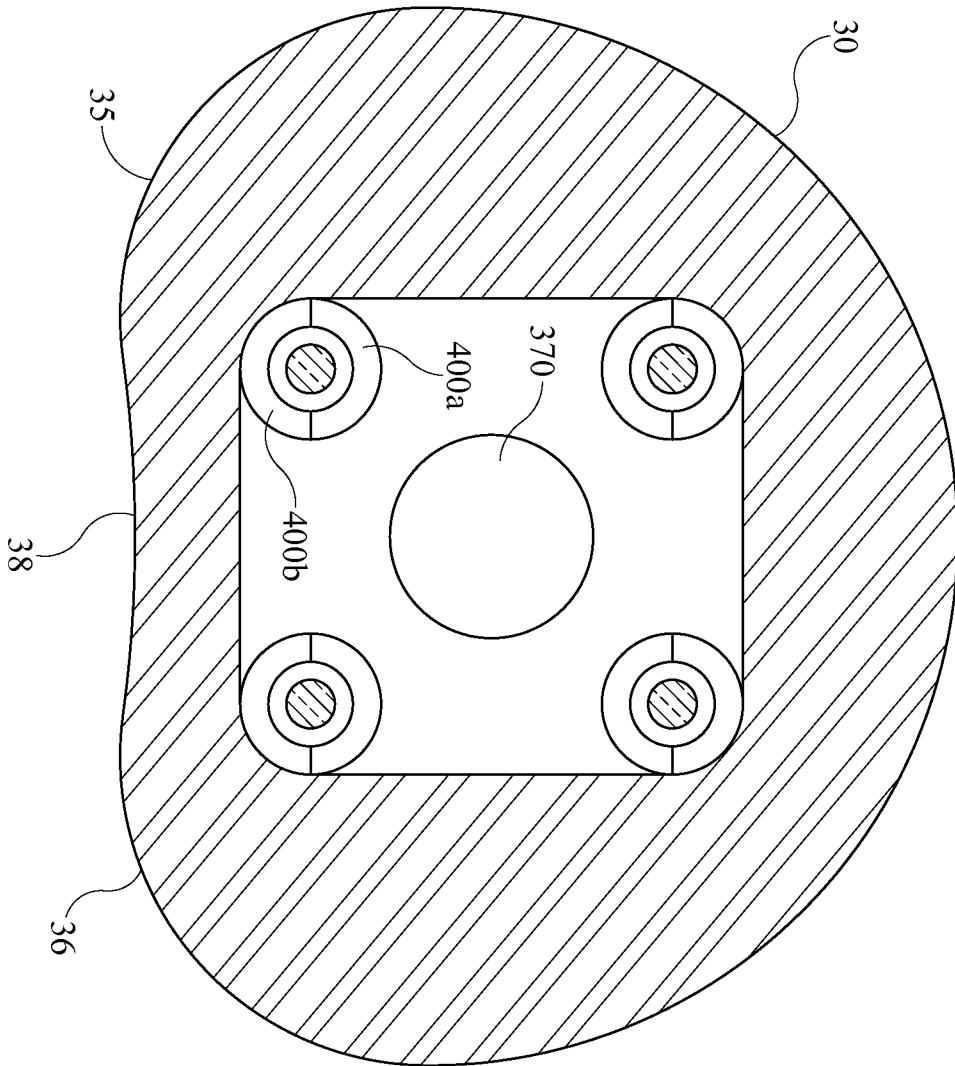

FIG. 20

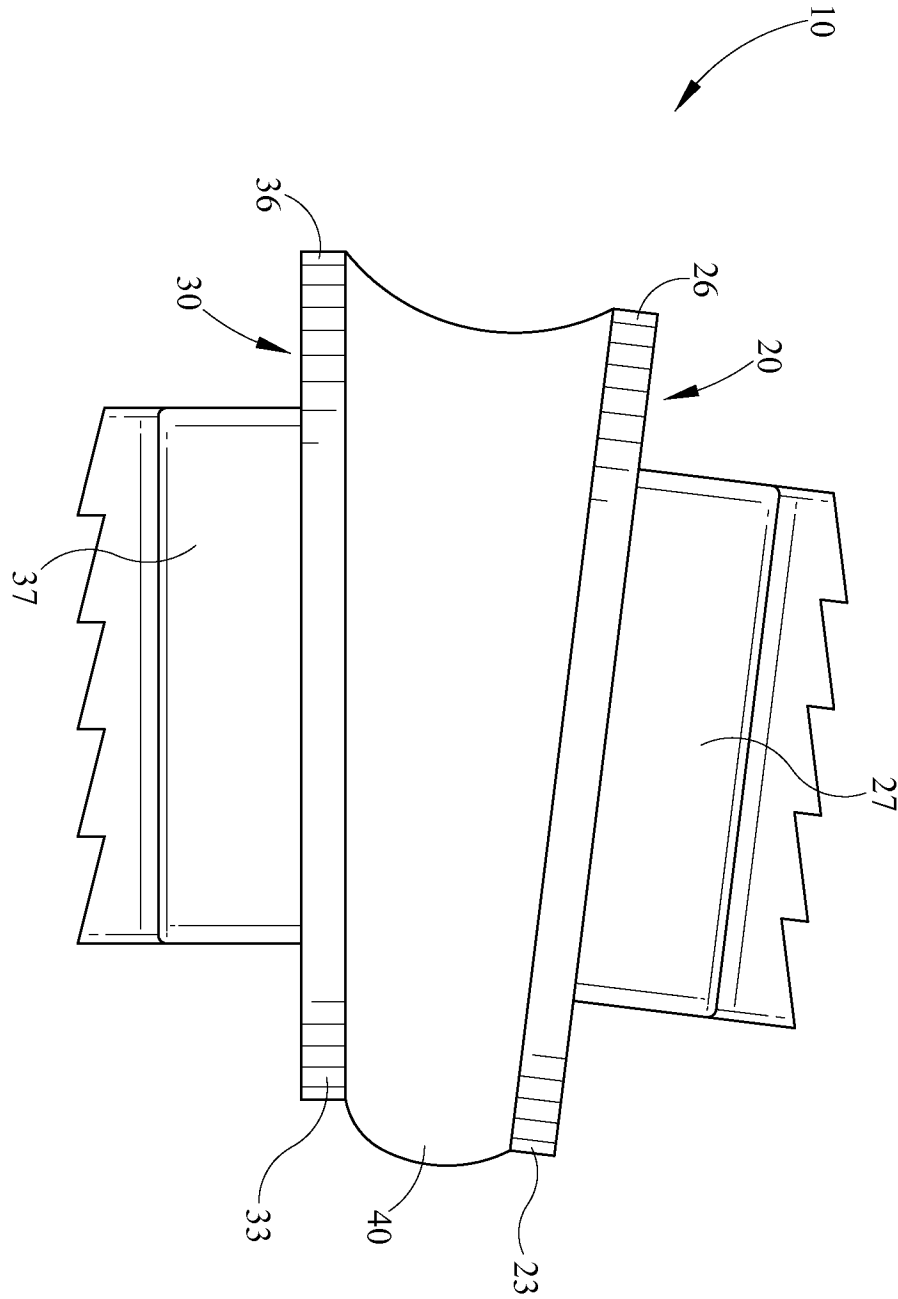

FIG. 21



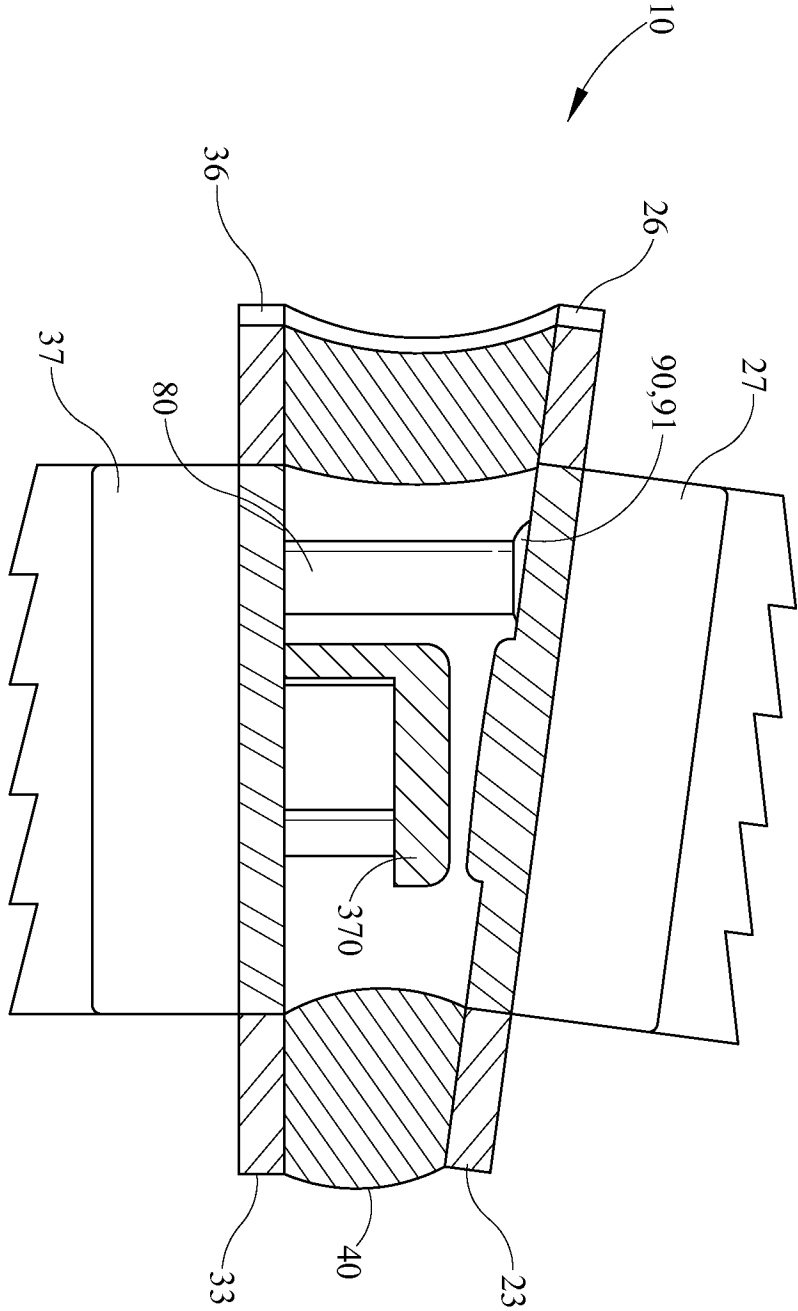

FIG. 23

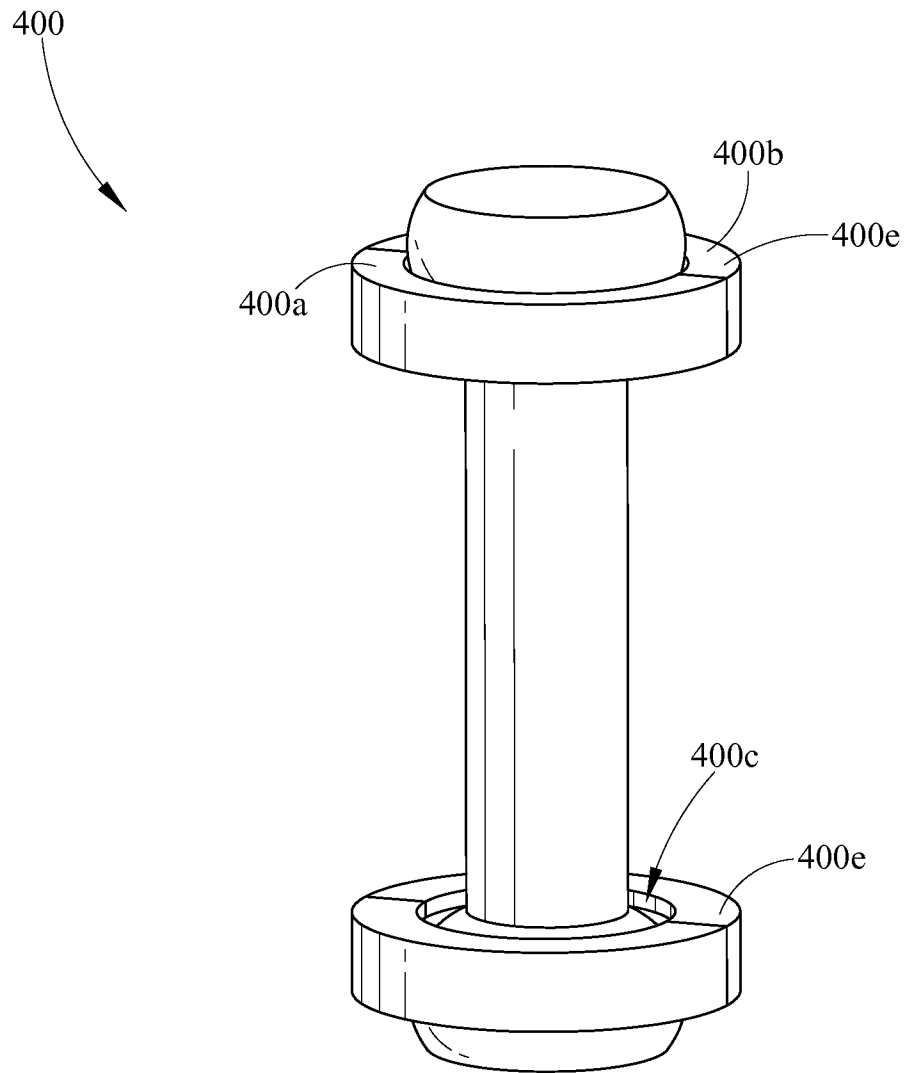

FIG. 24